



Carotid Duplex Report

Patient Name: MALDONADO, CAROL
DOB: 6-Jun-73

Physician: RASTOGI
Exam Date: 3-Aug-23

Right	ICA	CCA
*PSV:	77	71
*EDV:	20	23
RICA STENOSIS:	< 20%	

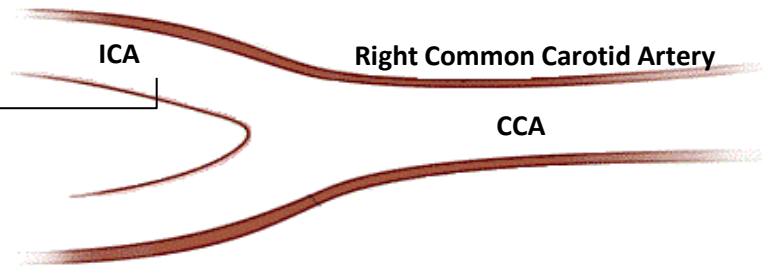

Left	ICA	CCA
*PSV:	79	69
*EDV:	38	30
LICA STENOSIS:	< 20%	

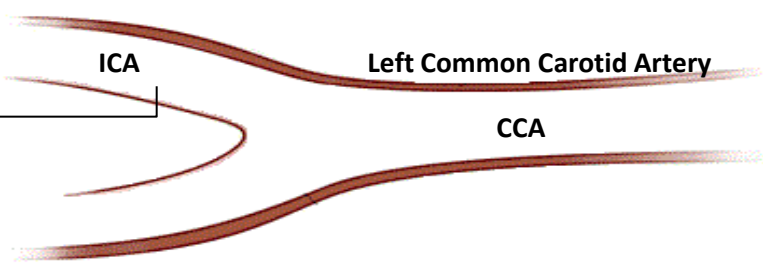

Left Vertebral Artery
Velocity: 55
Direction: Antegrade

Right Vertebral Artery
Velocity: 40
Direction: Antegrade

Vertebral Artery



COMMENT: Dynamic ultrasound scanning of the neck was performed with carotid duplex (Doppler & B-Mode ultrasound) arterial analysis including color flow and spectral analysis; Impression: Normal bilateral carotid duplex ultrasound exam.

Physicians Signature: _____



